Review Article



Nerve alterations in rhytidoplasty: a systematic literature review

Alterações nervosas na ritidoplastia: uma revisão sistemática

MARCO AURELLO DE SANCTIS¹ ELIZABETE PUNARO² PAULO HENRIQUE FACCHINA NUNES³ LUIS AUGUSTO PASSERI⁴*

Institution: Work conducted at the Faculty of Medical Sciences of the Universidade Estadual de Campinas (UNICAMP), Campinas, SP, Brazil.

> Article received: November 11, 2012. Article accepted: March 3, 2013.

DOI: 10.5935/2177-1235.2014RBCP0081

ABSTRACT

Introduction: Rhytidoplasty has become one of the most common aesthetic surgeries performed by plastic surgeons worldwide. Along with the increase in the number of surgeries performed, the number of procedure-related complications has also increased. In particular, nerve injuries are the major concern. By conducting a systematic review, the present study aimed to identify the main nerve structures injured during rhytidoplasty, by either the conventional or endoscopic technique. Methods: A systematic literature review was performed in the main databases currently used. Articles that met the inclusion criteria were analyzed in their entirety, and their references were checked. Finally, 20 studies were included. Results: In these 20 articles, 3,347 patients were evaluated and 142 nerve injuries found, of which 79 were of the facial nerve, 55 were of the trigeminal nerve, and eight were of the great auricular nerve. Of these, only two were definitive. The lesions were more prevalent (81%) with the video-assisted techniques than with the conventional techniques (19%). Conclusion: We found that the injuries of the temporal and buccal branches were more frequent during facelifts; and those of the great auricular nerve, during cervical rhytidoplasty. Although nerve injuries are infrequent in the literature, well-designed studies that aim to better understand these complications are lacking.

Keywords: Rhytidoplasty; Facial nerve; Trigeminal nerve; Cervical plexus.

RESUMO

Introdução: A ritidoplastia se tornou uma das cirurgias estéticas mais realizadas por cirurgiões plásticos ao redor do mundo. Junto com o aumento do número de cirurgias, a quantidade de complicações associadas ao procedimento também aumentou, sendo que as alterações nervosas são uma das que

¹MD, Resident in General Surgery at the Hospital de Clínicas, Universidade Estadual de Campinas (UNICAMP), Campinas, SP, Brazil.

²Undergraduate Student in Medicine, Faculdade de Ciências Médicas, Universidade Estadual de Campinas (UNICAMP), Campinas, SP, Brazil.

³MSc, Assistant Professor of Plastic Surgery, Department of Surgery, Faculdade de Ciências Médicas da Universidade Estadual de Campinas (UNICAMP), Campinas, SP, Brazil.

⁴Professor of Maxillo-Facial Surgery, Section of Plastic Surgery, Department of Surgery, Faculdade de Ciências Médicas da Universidade Estadual de Campinas (UNICAMP), Campinas, SP, Brazil.

despertam maiores preocupações. O presente estudo visa a identificar, por meio de uma revisão sistemática, as principais estruturas nervosas lesadas durante uma ritidoplastia, tanto por técnicas convencionais como endoscópicas. Métodos: Uma revisão sistemática da literatura foi realizada nas principais bases de dados utilizadas atualmente. Artigos que preencheram os critérios de inclusão foram analisados na íntegra e suas referências, verificadas. Ao final, 20 estudos foram incluídos. Resultados: Nestes 20 artigos, no total, foram avaliados 3.347 pacientes, sendo encontradas 142 lesões nervosas: 79 do nervo facial; 55 do nervo trigêmeo, e oito do nervo auricular magno. Destas, apenas duas foram definitivas. As lesões, proporcionalmente, foram mais comuns nas técnicas videoassistidas (81%), quando comparadas com as convencionais (19%). Conclusão: Encontramos que as lesões dos ramos temporal e bucal são mais frequentes no facelift e as do nervo auricular magno, na ritidoplastia cervical. Apesar de as lesões nervosas serem pouco frequentes na literatura, faltam estudos bem desenhados que busquem conhecer melhor estas complicações.

Descritores: Ritidoplastia; Nervo facial; Nervo trigêmeo; Plexo cervical.

INTRODUCTION

Rhytidoplasty is currently one of the most common aesthetic surgeries performed by plastic surgeons worldwide. Many techniques for facial rejuvenation have been described in the literature, the oldest of which was reported in 1919 by Passot¹, who described in detail a browlift. Since then, facial rejuvenation has gone through a constant evolution of surgical techniques, beginning with the simple classic procedures to composite techniques, involving various procedures. Currently, the number of minimally invasive and endoscopic surgeries has increased since the 1990s^{2,3}. Along with this increase, the number of procedure-related complications has grown, with nerve injuries being the major concern.

The present study aimed to identify by conducting a systematic review of the literature the main nerve structures injured during a rhytidoplasty, by either the conventional or endoscopic technique, regardless of the approach used, in order to direct plastic surgeons toward reducing the risk of complications from facial or cervical nerve injuries.

METHODS

The study began with a search of the topic in the following main electronic databases currently used: PUBMED, SCOPUS, and EMBASE. The following keywords were used in the following order:

- 1) Facelift
- 2) Paresthesia or paresis
- 3) (#1) and (#2)

The initial research strategy was to search articles pertaining to the relationship of the abovementioned words, in the abovementioned main databases. The titles and abstracts were read, and all the articles that were included in the study were analyzed in their entirety. The references were also rigorously researched in order to include articles of interest. All of the articles were accessed by two independent researchers (MAS and EP) by using the following inclusion criteria: texts in English and Portuguese, published over the past 15 years, patients of both sexes and older than 18 years, and no age limit. Duplicate articles were removed. Studies that used animals, corpses, or adolescents were excluded. All of the survey data were tabulated in a spreadsheet for statistical analysis of the data. The organogram that exemplifies the search is described in Figure 1.

RESULTS

The search revealed 20 articles. The following items were analyzed: country of origin; the number, sex, and age of the patients; the surgical technique used; the nerve injury found; and the time of postoperative control (Table 1). The country that produced the most number of articles of interest was the United States with nine, followed by Brazil and France with two articles each. South Korea, Lithuania, Argentina, United Kingdom, Singapore, Spain, and Turkey contributed one article each. The total number of patients involved was 3,347. The study of Tanna and Lindsey (2008)⁴ from the University of Washington had the largest number of individuals assessed (1000 patients). The articles by Malata and Abood (2009)⁵ and Newman (2006)⁶ from the United Kingdom and United States assessed the smallest number of patients (30 and 10 patients, respectively).

Some articles did not detail sex⁷⁻¹². In those that reported sex, 143 were men and 1,825 were women; therefore, only 7.2% patients were male. In our comparative analysis of mean age, we found that this ranged from 42.4 years for women to 69.8 years for

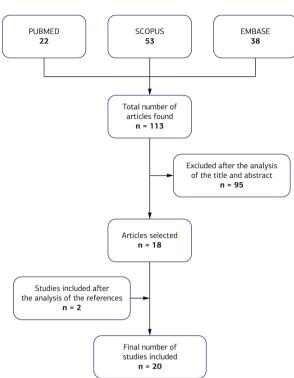

Flowchart of the database search strategy

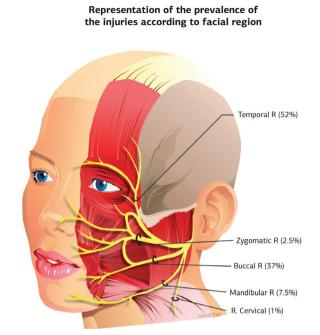

Figure 2. Of the 142 nerve injuries identified, 79 were of the facial nerve branches, of which 77% were caused by video-assisted techniques.

Figure 1. In total, 113 studies were initially found, but only 18 met the inclusion criteria. After the analysis of the references of these articles, two more were added, for a total of 20 studies.

men, the youngest and oldest being 29 years¹³ and 84 years, respectively¹⁴. The mean patient follow-up period also varied greatly according to study type. The smallest and most common study type had 6 months' follow-up^{4,6,15,16,} and the largest had 5.5 years¹⁷. Regardless of the specific surgical technique used, the rhytidoplasties were allocated into two groups as follows: those that used conventional or classic techniques, and those that were endoscopy or video assisted. In seven articles, the conventional technique was used, while 10 articles reported video-assisted techniques. In three articles^{8,11,14}, both techniques were used.

When we analyzed the anatomical regions addressed during facelifts, we observed that most authors opted toward the temporal fascia^{4-6,12,14,18} or in combination with dissection of the frontal fascia^{13,19}. The superficial musculoaponeurotic system (SMS) was only approached in six studies^{7,8,11,15,20,21}.

Regarding the nerve injuries involved in rhytidoplasty, the number of sensory injuries observed, which were mostly of the facial nerve compared with the trigeminal nerve, was much larger than that of motor injuries. In total, of 79 facial nerve injuries, 18 were caused by conventional rhytidoplasty and 61 were caused by the endoscopic rhytidoplasty (Figure 2). Of 55 trigeminal nerve injuries, 1 was caused by conventional rhytidoplasty and 54 were caused by endoscopic rhytidoplasty. Eight great auricular nerve injuries were incurred during cervical rhytidoplasty (Table 2). All of the injuries found were transitory, with the exception of those in the study by Sullivan et al. (1999)²⁰, who identified a permanent injury on the frontal branch of the facial nerve, which was caused during the training of residents in otolaryngology, and those in the study by Williams et al (2003)²², who found a permanent change in the maxillary branch of the trigeminal nerve.

Regarding the type of technique used, conventional rhytidoplasty was performed in 2,046 patients, whereas endoscopic rhytidoplasty was performed in 1,301 patients (61% versus 39%). When we separated the nerve injuries according to either conventional or endoscopic rhytidoplasty, we observed that the video-assisted technique presented a much higher prevalence of injuries than the classical techniques (81% versus 19%).

DISCUSSION

Rhytidoplasty is becoming increasingly common. The number of techniques published and their results vary greatly. The ability to restore the harmony of facial features requires rigor in applying the techniques, exquisite knowledge of the anatomy,

Patients (n)								
Author(s) (Ref.)	Country	Total	Men	Women	Mean age (Years)	Technique	Injuries	Follow-up (Months)
Almousa et al. ¹⁴	Singapore	46	16	30	69.8	CR/ER	One temporal r injury and two facial n paresthesias	10
Behmand and Guyuron ¹⁷	USA	100	8	92	56.5	ER	41 paresthesias supratroclear n	66
Celik et al. ²¹	Turkey	72	6	66	NI	\mathbf{ER}	11 paresthesias temporal r	NI
Dardour and Ktorza ²³	France	50	4	46	45	CR	Six temporary temporal r injuries	NI
Firmin et al. ⁷	France	420	NI	NI	NI	CR	Three marginal r and one buccal r injuries	12.5
Heinrichs and Kaidi ⁸	USA	200	NI	NI	54	CR/ER	Two paresthesias temporal r, and two infraorbital foramen n and three buccal r injuries	NI
Kim et al. ¹³	Korea	236	19	217	55.2	ER	Nine frontal r and five buccal r paresthesias	23
Little ⁹	USA	172	NI	NI	NI	\mathbf{ER}	14 buccal r paralysis	NI
Malata and Abood^5	United Kingdom	30	7	23	NI	ER	Two frontal r disesthesias	12
$Newman^6$	USA	10	0	10	42.4	ER	One zygomatic r paralysis	6
Patrocínio et al. ¹⁹	Brazil	62	2	60	48	CR	One great auricular nerve injury	12
Patrocínio et al. ¹⁵	Brazil	67	2	65	48.3	\mathbf{ER}	One frontal r paresthesia	6
$\operatorname{Ramirez}^{10}$	USA	200	NI	NI	NI	ER	Two oral r and one zygomatic r paralysis	NI
Sullivan et al. ²⁰	USA	96	18	78	57	CR	Three marginal r injuries, seven sensory injuries	13
Tabatabai and Spinelli ¹¹	USA	193	NI	NI	NI	CR/ER	One supratroclear r and one supraorbital injuries	NI
Tanna and Lindsey ⁴	USA	1000	50	950	57	CR	No injury	6
Tapia et al. ¹²	Spain	194	NI	NI	NI	CR	One buccal r and one zygomatic r paresthesias	NI
Tuccillo et al. ¹⁸	Argentina	32	0	32	NI	CR	Two frontal r paresthesias	15
Viksraitis et al. ¹⁶	Lithuania	67	2	65	46	ER	Two frontal r, one buccal r, and 1 infraorbital injuries	6
Williams et al. ²²	USA	100	9	91	NI	CR	Three frontal r injuries and one buccal r injury	23

Table 1. Articles of interest with the main variables.

Ref.: Reference; NI: Not Informed; CR: Conventional rhytidoplasty; ER: Endoscopic rhytidoplasty; r: branch; n: nerve.

Table 2. Nerve	lesions (location >	× tec	hnique,	n =	142).
----------------	-----------	------------	-------	---------	-----	-------

DI (11 1 (0 1 1	T 1 1
Rhytidoplasty	Conventional	Endoscopic
Facial Nerve	18	61
- Frontal/temporal branch	7	34
- Zygomatic branch	1	1
- Buccal branch	3	26
- Marginal mandibular	6	-
branch		
- Cervical branch	1	-
The trigeminal nerve	1	54
- Ophthalmic branch	-	51
- Maxillary branch	1	3
Great auricular nerve	8	-
Total	27	115

and artistic sensibility to individualize the surgical objective for each patient¹¹. Failure to observe these basic laws can lead to extremely undesirable changes, some permanent.

The complications of rhytidoplasty are well known, including hematoma, alopecia, hypertrophic scar, infection, facial contour deformity, and sensory and motor lesions. Hematoma is still the most common complication; however, if controlled early, it has little effect on the final surgical result²⁴.

Great auricular nerve injury is the most common nerve injury related to cervical rhytidoplasty¹⁶. In a residency program, Sullivan et al.²⁰, during the assessment of sensory injuries in rhytidoplasty, found six cases of temporary paresthesia in the ear and one case that evolved permanent sensory loss of the auricular region due to great auricular nerve injury.

Transient paresthesia and hyperesthesia of the lower two-thirds of the middle ear, the preauricular region, and neck usually last from 2 to 6 weeks and are the result of inevitable injury to a small amount of nervous tissue in the surgical area of rhytidoplasty. The permanent sensory injury in the lower portion of the ear, in turn, is generally due to deep dissection of the middle portion of the sternocleidomastoideus muscle²⁵.

The mechanism of sensory injury more commonly involved anesthesia infiltration, nerve perforation by the anesthesia needle, and deep and extensive dissection, in addition to swelling or injury of the nerve during electrocautery. In the articles included in this review, no reference was made on the use of the latter methodology. However, in the study of Firmin et al.⁷, a device similar to a cautery, the harmonic blade, was used. In this study, only four cases of temporary paralysis of the facial nerve were observed, all of which were completely resolved in 3 postoperative months.

In general, paresthesia caused by anesthesia infiltration spontaneously resolve in a few hours, when the anesthetic effect ceases. However, the temporary injury can last from 24 hours up to weeks and is usually caused by direct injury to the nerve 20 . In our review, we observed a large variation in the recovery of temporary nerve lesions. The minimum recovery period was 41 days for an injury to the temporal branch of the facial nerve in the study by Heinrichs and Kaidi in 1998⁸. The maximum recovery period was 2 years in a patient with an injury of the supratroclear branch of the ophthalmic nerve incurred during a facelift, in the study by Behmand and Guyuron in 2006¹⁷. However, we observed that in most of the articles analyzed, the most common recovery interval was between 6 weeks and 6 months^{5-7,9,13,14,19}.

Permanent facial nerve injury is a rare complication, whereas temporary injuries are much more common. In a review of the literature conducted by Rubin and Simpson²⁶ in 1996, in 7,000 cases of superficial rhytidoplasty, only 55 cases were motor injuries, the most common being of the temporal branch, followed by the marginal mandibular nerve. Of the 55 cases, only seven were definitive. In our review of 3,347 patients, 139 had some degree of temporary injury, only two of which were permanent. One of the permanent injuries was of the maxillary branch of the trigeminal nerve incurred during a browlift^{22.} The patient progressed with permanent loss of sensitivity of the region supplied by this nerve. The second case was of the great auricular nerve, incurred during a cervical rhytidoplasty in a residency program, as described before²⁰

Although the prevalence of injuries varies greatly depending on the study, all studies agree that the frontal and marginal mandibular branches of the facial nerve have the highest risk of injury and permanent dysfunction during a facelift²⁵. The mechanisms of injury to the marginal branch include transection during deep dissection of the subplatysmal flap, plication sutures, tissue traction, and cervical liposuction in the subplatysmal plane. Ellenbogen²⁸ described two cases of transient pseudoparalysis of the marginal mandibular branch due to an injury in the cervical branch. These injuries can be distinguished from injuries of the marginal mandibular branch because these patients can still evert the lower lip because of preservation of the function of the mentalis muscle. The vulnerable point to injury of the marginal mandibular nerve is after leaving the deep cervical fascia, when it runs on the anterior face of the jaw, in the region of the facial artery²⁷.

Regardless of the article analyzed, in all of the studies, we opted for a conservative assessment of nerve injuries. In none of these studies was any directed clinical treatment proposed.

In our systematic review, we observed that the video-assisted techniques presented a higher prevalence of nerve injuries than the classical techniques (81% versus 19%). Although only few studies have addressed this topic in the literature, it is true that in the United States, the endoscopic technique has been progressively abandoned because of the high cost of the equipment, the long learning curve, or the long operative time required for this procedure. In fact, in that country, more attention has been given to approaches that require reduced access but by using the conventional techniques²⁹.

CONCLUSION

The actual incidence of nerve injuries in rhytidoplasty has not yet been determined. Prospective studies are required that more accurately objectively and critically assess the sensitivity, and facial and cervical movements of patients. This systematic review reaffirms the statements of other authors on the main facial changes and still managed to observe that these lesions are more prevalent when endoscopic procedures are performed.

REFERENCES

- 1. Passot R. La chirurgie esthétique des rides du visage. Presse Med. 1919;27:258-60.
- 2. Isse NG. Endoscopic forehead lift. Evolution and update. Clin Plast Surg. 1995;22(4):661-73. PMid:8846634.
- Ozerdem OR, Vasconez LO, de la Torre J. Upper face-lifting. Facial Plast Surg Clin North Am. 2006;14(3):159-65. http:// dx.doi.org/10.1016/j.fsc.2006.04.001. PMid:16908382
- 4. Tanna N, Lindsey WH. Review of 1,000 consecutive short-scar rhytidectomies. Dermatol Surg. 2008;34(2):196-202, discussion 202-3. http://dx.doi.org/10.1097/00042728-200802000-00008. PMid:18093201
- 5. Malata CM, Abood A. Experience with cortical tunnel fixation in endoscopic brow lift: the "bevel and slide" modification. Int J

Surg. 2009;7(6):510-5. http://dx.doi.org/10.1016/j.ijsu.2009.08.013. PMid:19800433

- 6. Newman J. Safety and efficacy of midface-lifts with an absorbable soft tissue suspension device. Arch Facial Plast Surg. 2006;8(4):245-51. http://dx.doi.org/10.1001/archfaci.8.4.245. PMid:16847170
- Firmin FO, Marchac AC, Lotz NC. Use of the harmonic blade in face lifting: a report based on 420 operations. Plast Reconstr Surg. 2009;124(1):245-55. http://dx.doi.org/10.1097/ PRS.0b013e3181ab130f. PMid:19568088
- Heinrichs HL, Kaidi AA. Subperiosteal face lift: a 200-case, 4-year review. Plast Reconstr Surg. 1998;102(3):843-55. http:// dx.doi.org/10.1097/00006534-199809010-00036. PMid:9727455
- Little JW. Three-dimensional rejuvenation of the midface: volumetric resculpture by malar imbrication. Plast Reconstr Surg. 2000;105(1):267-85, discussion 286-9. http://dx.doi. org/10.1097/00006534-200001000-00044. PMid:10626999
- 10. Ramirez OM. Three-dimensional endoscopic midface enhancement: a personal quest for the ideal cheek rejuvenation. Plast Reconstr Surg. 2002;109(1):329-40, discussion 341-9. http:// dx.doi.org/10.1097/00006534-200201000-00052. PMid:11786834
- 11. Tabatabai N, Spinelli HM. Limited incision nonendoscopic brow lift. Plast Reconstr Surg. 2007;119(5):1563-70. http:// dx.doi.org/10.1097/01.prs.0000256073.49355.fc. PMid:17415251
- 12. Tapia A, Ruiz-de-Erenchun R, Rengifo M. Combined approach for facial contour restoration: treatment of malar and cheek areas during rhytidectomy. Plast Reconstr Surg. 2006;118(2):491-7, discussion 498-501. http://dx.doi.org/10.1097/01. prs.0000235265.26138.66. PMid:16874222
- 13. Kim IG, Oh JK, Baek DH. Personal experiences and algorithm of endoscopically assisted subperiosteal face lift in Orientals for 5 years. Plast Reconstr Surg. 2001;108(6):1768-79, discussion 1780-1. http://dx.doi.org/10.1097/00006534-200111000-00053. PMid:11711962
- 14.Almousa R, Amrith S, Sundar G. Browlift—a South East Asian experience. Orbit. 2009;28(6):347-53. http://dx.doi. org/10.3109/01676830903104652. PMid:19929658
- 15. Patrocínio LG, Reinhart RJY, Patrocínio TG, Patrocínio JA. Frontoplastia endoscópica: três anos de experiência. Rev Bras Otorrinol. 2006;72(5):624-30. http://dx.doi.org/10.1590/ S0034-72992006000500008.
- 16. Viksraitis S, Astrauskas T, Karbonskiene A, Budnikas G. Endoscopic aesthetic facial surgery: technique and results. Medicina (Kaunas). 2004;40(2):149-55. PMid:15007274.
- 17. Behmand RA, Guyuron B. Endoscopic forehead rejuvenation: II. Long-term results. Plast Reconstr Surg. 2006;117(4):1137-43, discussion 1144. http://dx.doi.org/10.1097/01.prs.0000215331.89085. a6. PMid:16582776
- 18. Tuccillo F, Jacovella P, Zimman O, Repetti G. An alternative approach to brow lift fixation: temporoparietalis fascia, galeal,

and periosteal imbrication. Plast Reconstr Surg. 2007;119(2):692-702. http://dx.doi.org/10.1097/01.prs.0000246526.59290.57. PMid:17230109

- 19. Patrocínio JA, Patrocínio LG, Aguiar ASF. Complicações de ritidoplastia em um service de residência médica em otorrinolaringologia. Rev Bras Otorrinolaringol (Engl Ed). 2002;68(3):338-42. http://dx.doi.org/10.1590/S0034-72992002000300008.
- 20. Sullivan CA, Masin J, Maniglia AJ, Stepnick DW. Complications of rhytidectomy in an otolaryngology training program. Laryngoscope. 1999;109(2 Pt 1):198-203. http://dx.doi. org/10.1097/00005537-199902000-00005. PMid:10890765
- 21. Celik M, Tuncer S, Buyukcayir I. Modifications in endoscopic facelifts. Ann Plast Surg. 1999;42(6):638-43. http://dx.doi.org/10.1097/0000637-199906000-00010. PMid:10382801
- 22. Williams EF III, Vargas H, Dahiya R, Hove CR, Rodgers BJ, Lam SM. Midfacial rejuvenation via a minimal-incision browlift approach: critical evaluation of a 5-year experience. Arch Facial Plast Surg. 2003;5(6):470-8. http://dx.doi.org/10.1001/ archfaci.5.6.470. PMid:14623683
- 23.Dardour JC, Ktorza T. Endoscopic deep periorbital lifting: study and results based on 50 consecutive cases. Aesthetic Plast Surg. 2000;24(4):292-8. http://dx.doi.org/10.1007/s002660010049. PMid:10954794
- 24. Daane SP, Owsley JQ. Incidence of cervical branch injury with "marginal mandibular nerve pseudo-paralysis" in patients undergoing face lift. Plast Reconstr Surg. 2003;111(7):2414-8. http://dx.doi.org/10.1097/01.PRS.0000061004.74788.33. PMid:12794490
- 25.McCollough EG, Perkins SW, Langsdon PR. SASMAS suspension rhytidectomy: rationale and long-term experience. Arch Otolaryngol Head Neck Surg. 1989;115(2):228-34. http:// dx.doi.org/10.1001/archotol.1989.01860260102023. PMid:2643976
- 26. Rubin LR, Simpson RL. The new deep plane face lift dissections versus the old superficial techniques: a comparison of neurologic complications. Plast Reconstr Surg. 1996;97(7):1461-5. http:// dx.doi.org/10.1097/00006534-199606000-00024. PMid:8643732
- 27.Biggs TM. Endoscopic brow lift: a retrospective review of 628 consecutive cases over 5 years. Plast Reconstr Surg. 2004;113(7):2219, author reply 2219-20. http://dx.doi.org/10.1097/01. PRS.0000123600.67295.57. PMid:15253222
- 28. Ellenbogen R. Pseudo-paralysis of the mandibular branch of the facial nerve after platysmal face-lift operation. Plast Reconstr Surg. 1979;63(3):364-8. http://dx.doi.org/10.1097/00006534-197903000-00012. PMid:419214
- 29. Chiu ES, Baker DC. Endoscopic brow lift: a retrospective review of 628 consecutive cases over 5 years. Plast Reconstr Surg. 2003;112(2):628-33, discussion 634-5. http://dx.doi. org/10.1097/01.PRS.0000071042.11435.2E. PMid:12900626

*Corresponding author:

Luis Augusto Passeri

Faculty of Medical Sciences - Unicamp - Rua Tessália Vieira de Camargo, 126 Cidade Universitária "Zeferino Vaz," Campinas, SP, Brazil CEP 13983-887 E-mail: passeri@fcm.unicamp.br